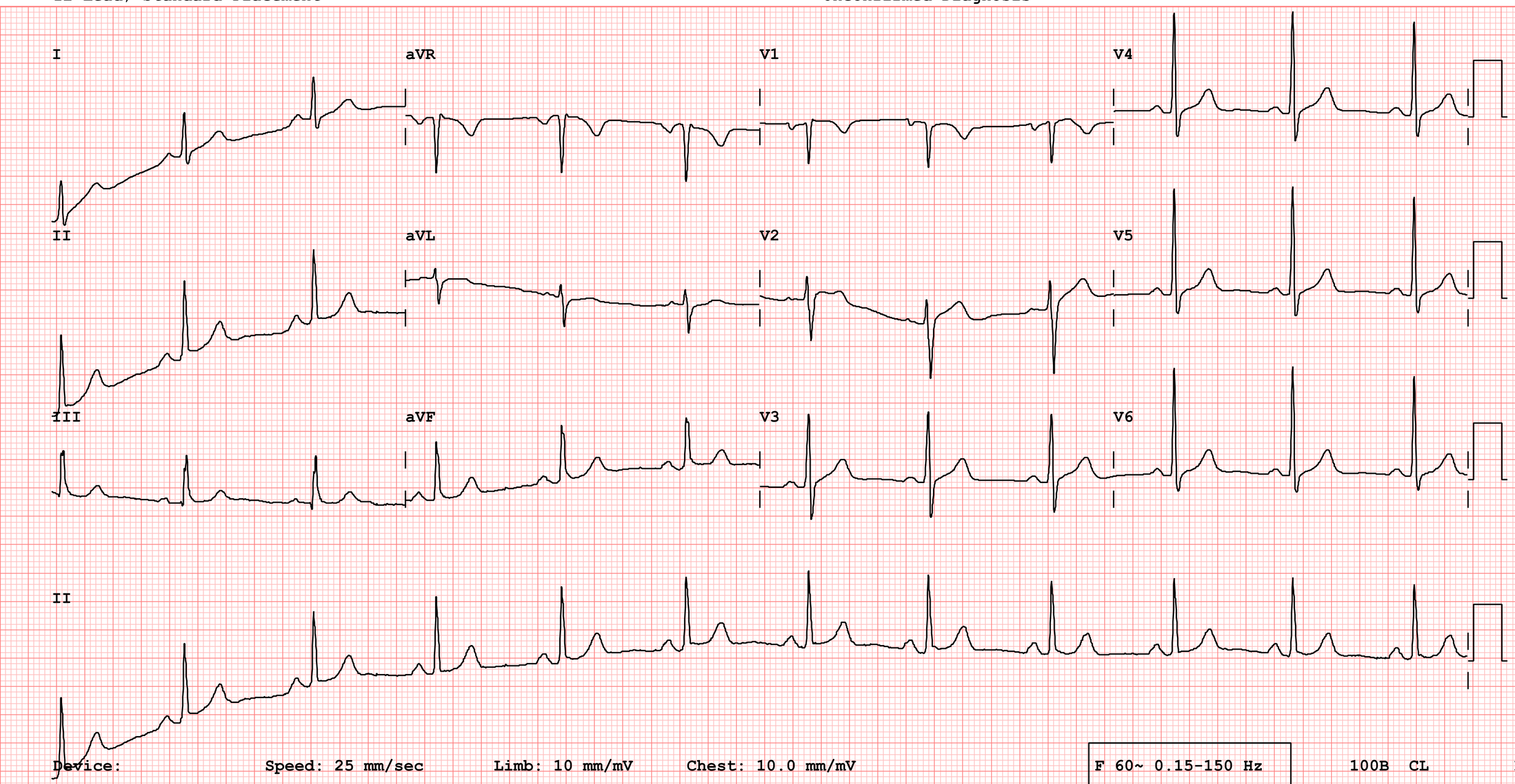
SHANIGARAPU MOGILI 15/11/2020 11:26:38

55 Years Male SRINIVASA HEART CENTRE,HNK,WGL.

Rate	69	. SINUS RHYTHM.....normal P axis, V-rate 50- 99
RR	870	. PROBABLE LEFT ATRIAL ENLARGEMENT.....P >50mS, <-0.10mV V1
PR	152	. ST ELEVATION SUGGESTS ACUTE PERICARDITIS.....ST >0.10mV, ant/lat/inf
QRSD	89	. BASELINE WANDER IN LEAD(S) I,II,III,aVR,aVF,V1,V3,V4,V5,V6
QT	361	
QTcB	387	
QTcF	378	
--AXIS--		
P	53	
QRS	69	
T	53	

- ABNORMAL ECG -

12 Lead; Standard Placement Unconfirmed Diagnosis



Device: Speed: 25 mm/sec Limb: 10 mm/mV Chest: 10.0 mm/mV F 60~ 0.15-150 Hz 100B CL P?